

LETTER

Patterns of cerebral and cerebellar white matter degeneration in ALS

INTRODUCTION

The identification of a core spatial pattern of white matter pathology in amyotrophic lateral sclerosis (ALS) is essential for the development of MRI-based diagnostic protocols. However, the description of disease-defining white matter changes is confounded by the genetic, neuropsychological and clinical heterogeneity of ALS. Over 50 diffusion tensor imaging (DTI) papers have been published in ALS to date, and while corticospinal tract and corpus callosum involvement is invariably highlighted, DTI studies are conflicting regarding the degree of extramotor and cerebellar white matter degeneration. Nonetheless, there is an evolving recognition that motor disability in ALS is complicated by extrapyramidal dysfunction¹ and cerebellar involvement.² The notion, that cerebellar pathology may contribute to non-motor manifestations, such as impairments in language, attention and social cognition, is also increasingly recognised.³ Recently, cerebellar changes in ALS and frontotemporal lobar degeneration (FTLD) have been specifically linked with the *C9orf72* hexanucleotide repeat expansion,⁴ raising the question whether cerebellar degeneration is an important feature of *C9orf72* negative ALS.

METHODS

In order to evaluate cerebellar white matter involvement in ALS, a comprehensive DTI study has been carried out with 42 healthy controls, 27 cognitively intact *C9orf72* negative patients with ALS, and nine patients with ALS carrying the *C9orf72* hexanucleotide expansion. All patients tested negative for a panel of other gene mutations implicated in ALS, including *FUS*, *SOD1*, *TARDBP*, *ANG*, *VAPB*, *VCP*, *OPTN*, *SETX* and *ALS2*. All three study groups were matched for age and patient groups were matched for disease duration: *C9orf72* negative ALS group (n=27, mean age 59.7 (SD 10.6), gender 13M/14F, mean disease duration 26.7 (SD 23) months), *C9orf72* positive ALS group (n=9, mean age 54.1 (SD 10.42), gender 7M/2F, mean disease duration 27.5 (SD 10.1) months), healthy controls (n=42, mean age 59.6 (SD 9.46), gender 22M/20F). All participants

provided informed consent in accordance to the Medical Ethics Approval of the research project (Beaumont Hospital, Dublin, Ireland). Participating patients with ALS had probable or definite ALS according to the El Escorial criteria. All patients underwent detailed neuropsychological assessment, testing domains of executive function, language, behaviour, memory, phonemic and semantic fluency, and visuospatial function.

MR data were acquired on a 3 T Philips Achieva system with gradient strength 80 mT/m and slew rate 200 T/m/s using an eight-channel receive-only head coil. DTI were acquired using a spin-echo planar imaging (SE-EPI) sequence with a 32-direction Stejskal-Tanner diffusion encoding scheme: field of vision (FOV) = 245 × 245 × 150 mm, spatial resolution = 2.5 mm³, 60 slices with no interslice gap, repetition time (TR)/echo time (TE) = 7639/59 ms, SENSE factor = 2.5, b values = 0, 1100 s/mm², with spectral presaturation with inversion recovery (SPIR) fat suppression and dynamic stabilisation and an acquisition time of 5 min 41 s. Subsequent to Eddy current corrections and brain extraction, fractional anisotropy (FA), axial diffusivity (AD), mean diffusivity (MD) and radial diffusivity (RD) images were created by fitting a tensor model to the raw diffusion data. All participant's data were then aligned into a common space by non-linear registration using the Tract-Based Spatial Statistics (TBSS) module of the FSL image analysis suite. Following the non-linear registration and skeletonisation, each participant's FA, MD, RD and AD image was merged into a single four-dimensional image file and a mean FA mask was created. Permutation-based nonparametric inference was used for the voxelwise comparison of diffusion parameters between the study groups controlling for age and gender, and applying the threshold-free cluster enhancement (TFCE) method. Additionally, comparisons of *C9orf72* negative and positive patients were corrected for disease duration. For the region-of-interest (ROI) analyses, a skeletonised cerebellar white matter mask was created based on the study-specific mean FA skeleton, which was masked by the cerebellar map of the Montreal Neurological Institute (MNI) probability atlas, thresholded at 50%. Cerebellar ROI-based analyses were carried out within this white matter mask.

RESULTS

Similarly to previous studies,⁵ the whole-brain analyses demonstrated that the white matter regions that are primarily affected

in *C9orf72* negative ALS compared with controls include the corticospinal tracts, the bilateral white matter subjacent to the primary motor cortices and the body of the corpus callosum. These changes were significant at $p < 0.01$ following TFCE corrections for FA and RD and at $p < 0.05$ for MD accounting for age and gender. However, at the less stringent statistical threshold of $p < 0.05$, FA and RD also captured diffusivity differences in the cerebellum, brain stem, occipital lobes, opercular and insular regions. Using the cerebellar white matter mask for ROI analyses, bilateral, symmetrical cerebellar white matter pathology was captured based on axial, radial and MD values in the *C9orf72* negative cohort (figure 1). Moreover, *C9orf72* positive patients demonstrated multiple cerebellar white matter regions with decreased axial, mean and RD compared with *C9orf72* negative patients.

DISCUSSION

Our study confirmed a core ALS white matter signature; incorporating the corpus callosum, corticospinal tracts and the precentral gyrus white matter and highlighted additional cerebellar, brain stem and occipital white matter changes. The key finding of our study is that a relatively homogeneous cohort of patients with ALS, with no evidence of cognitive impairment, who tested negative for a comprehensive panel of ALS causing mutations, demonstrated extensive cerebellar white matter pathology in vivo.

While cerebellar white matter degeneration in ALS is likely to contribute to the heterogeneous motor and neuropsychological deficits observed clinically, relatively little specific attention has been paid to cerebellar changes in ALS imaging studies to date. Pathology studies have focused primarily on cerebellar changes in association with the *C9orf72* hexanucleotide repeat expansion⁴; whereas our results indicate that cerebellar changes also occur in those with no known pathogenic genetic variants.

The main methodological limitation of the study is using tract-based spatial statistics alone, which is an excellent tool to explore voxelwise changes in white matter integrity, but provides limited information on alterations in corticocortical and corticobasal connectivity. Therefore, additional studies combining skeleton-based methods, tractography, connectomic mapping and functional techniques are required to comprehensively characterise the full spectrum of cerebellar degeneration in ALS and its clinical manifestations.

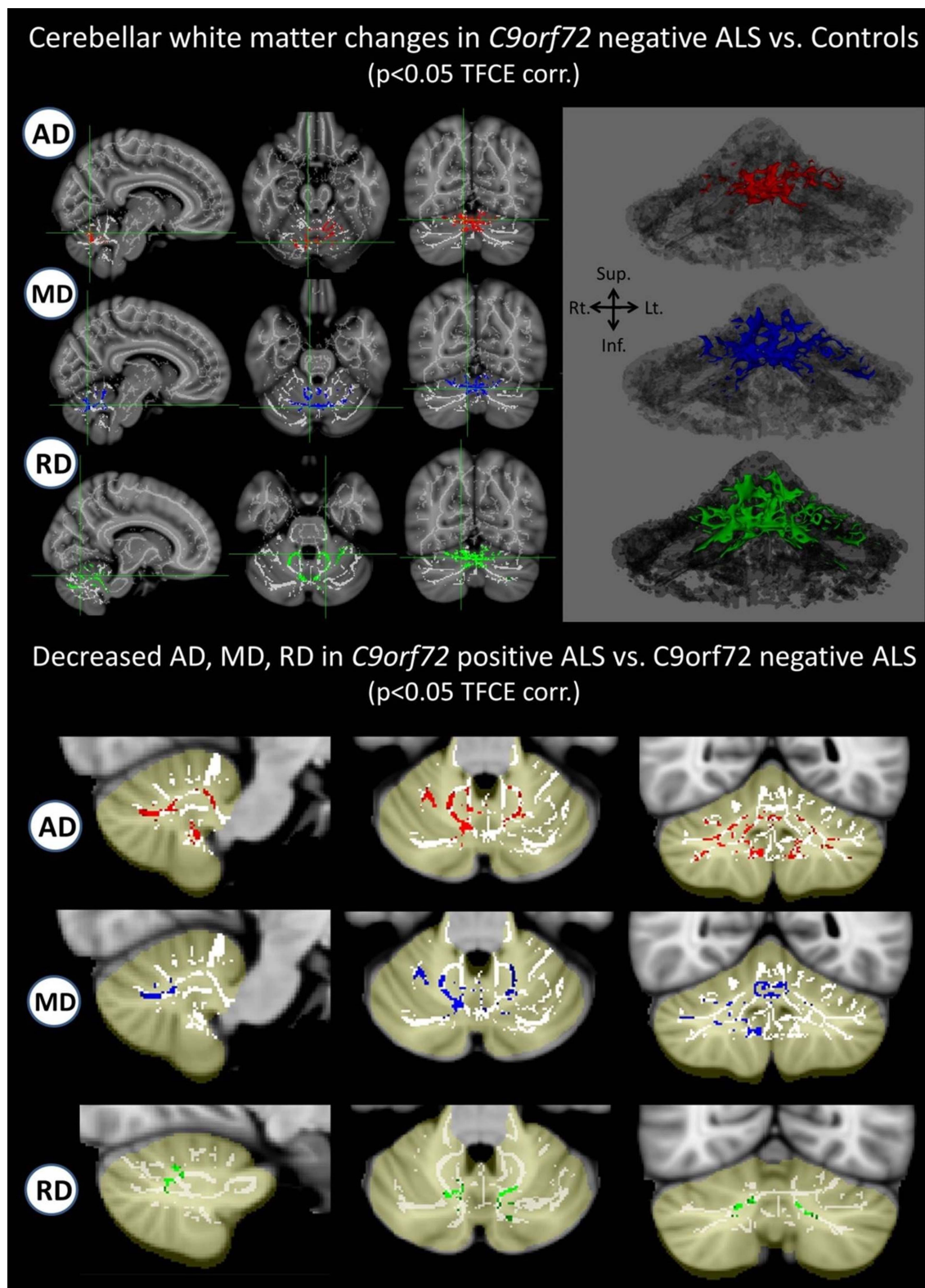

Figure 1 Patterns of cerebellar white matter involvement in amyotrophic lateral sclerosis (ALS). Top half: cerebellar white matter changes in ALS compared to healthy controls using a skeletonised cerebellar region-of-interest mask corrected for multiple comparisons, age and gender at $p < 0.05$. Bottom half: cerebellar white matter differences between *C9orf72* negative and positive patients with ALS, accounting for age, gender and disease duration. threshold-free cluster enhancement (TFCE) corrected at $p < 0.05$ (AD, axial diffusivity; MD, mean diffusivity; RD, radial diffusivity).

P Bede,¹ M Elamin,¹ S Byrne,¹ R L McLaughlin,² K Kenna,² A Vajda,¹ A Fagan,³ D G Bradley,² O Hardiman¹

¹Biomedical Sciences Institute, Trinity College Dublin, Dublin, Ireland

²Smurfit Institute of Genetics, Trinity College Dublin, Dublin, Ireland

³Centre for Advanced Medical Imaging, St James's Hospital and Trinity College Dublin, Dublin, Ireland

Correspondence to Dr Peter Bede, Biomedical Sciences Institute, Trinity College Dublin, Room 5.43, Pearse Street, Dublin 2, Ireland; bedepeter@hotmail.com

Contributors PB and OH were involved in the conceptualisation and design of the study and drafting of the manuscript. PB was involved in the acquisition and analysis of MRI data. ME, SB, RLM, KK, AV and DGB were involved in the clinical, genetic and neuropsychological characterisation of participating patients. AF contributed to the optimisation of MRI protocols and pulse sequences. Statistical analysis was conducted by PB.

Funding This work was supported by the Elan Fellowship in Neurodegeneration, the Health Research Board (HRB—Ireland, grant number HPF/2009/17) and the Research Motor Neuron (RMN-Ireland) foundation. OH's research group has also received funding from the European Community's Seventh Framework Programme (FP7/2007-2013) under grant agreement n [259867] (EUROMOTOR), the EU-Joint Programme for Neurodegeneration (JPND) SOPHIA project and an unrestricted research grant from Elan Pharmaceuticals.

Competing interests OH has received speaking honoraria from Janssen Cilag, Biogen Idec, Sanofi Aventis and Merck-Serono; she has been a member of advisory panels for Biogen Idec, Allergen, Cytokinetics, Ono Pharmaceuticals and Sanofi Aventis.

Ethics approval The presented study has been approved by the Ethics (Medical Research) Committee of Beaumont Hospital, Dublin, Ireland.

Provenance and peer review Not commissioned; externally peer reviewed.

Data sharing statement The corresponding author (PB) had full access to all the data in the study and takes responsibility for the integrity of the data and the accuracy of the data analysis.



OPEN ACCESS

Open Access This is an Open Access article distributed in accordance with the Creative Commons Attribution Non Commercial (CC BY-NC 4.0) license, which permits others to distribute, remix, adapt, build upon this work non-commercially, and license their derivative works on different terms, provided the original work is properly cited and the use is non-commercial. See: <http://creativecommons.org/licenses/by-nc/4.0/>

by-nc/4.0/

To cite Bede P, Elamin M, Byrne S, *et al.* *J Neurol Neurosurg Psychiatry* Published Online First: [please include Day Month Year] doi:10.1136/jnnp-2014-308172

Received 24 March 2014

Revised 21 June 2014

Accepted 25 June 2014

J Neurol Neurosurg Psychiatry 2014;**0**:1–3.
doi:10.1136/jnnp-2014-308172

REFERENCES

- 1 Pradat P-F, Bruneteau G, Munerati E, *et al.* Extraparallel stiffness in patients with amyotrophic lateral sclerosis. *Mov Disord* 2009;24:2143–8.
- 2 Prell T, Grosskreutz J. The involvement of the cerebellum in amyotrophic lateral sclerosis. *Amyotroph Lateral Scler Frontotemporal Degener* 2013;14:507–15.
- 3 Buckner RL. The cerebellum and cognitive function: 25 years of insight from anatomy and neuroimaging. *Neuron* 2013;80:807–15.
- 4 Mackenzie IR, Frick P, Neumann M. The neuropathology associated with repeat expansions in the C9orf72 gene. *Acta Neuropathol* 2014;127:347–57.
- 5 Bede P, Bokde AL, Byrne S, *et al.* Multiparametric MRI study of ALS stratified for the C9orf72 genotype. *Neurology* 2013;81:361–9.



Patterns of cerebral and cerebellar white matter degeneration in ALS

P Bede, M Elamin, S Byrne, R L McLaughlin, K Kenna, A Vajda, A Fagan, D G Bradley and O Hardiman

J Neurol Neurosurg Psychiatry published online July 21, 2014

Updated information and services can be found at:

<http://jnnp.bmj.com/content/early/2014/07/21/jnnp-2014-308172>

These include:

References

This article cites 5 articles, 0 of which you can access for free at:
<http://jnnp.bmj.com/content/early/2014/07/21/jnnp-2014-308172#BIBL>

Open Access

This is an Open Access article distributed in accordance with the Creative Commons Attribution Non Commercial (CC BY-NC 4.0) license, which permits others to distribute, remix, adapt, build upon this work non-commercially, and license their derivative works on different terms, provided the original work is properly cited and the use is non-commercial. See: <http://creativecommons.org/licenses/by-nc/4.0/>

Email alerting service

Receive free email alerts when new articles cite this article. Sign up in the box at the top right corner of the online article.

Topic Collections

Articles on similar topics can be found in the following collections

[Open access](#) (149)

Notes

To request permissions go to:

<http://group.bmj.com/group/rights-licensing/permissions>

To order reprints go to:

<http://journals.bmj.com/cgi/reprintform>

To subscribe to BMJ go to:

<http://group.bmj.com/subscribe/>